Spinal Cord Anatomy

**Remember: You can use
Dorsal or Posterior**

Dorsal Funiculus

Lateral Funiculus



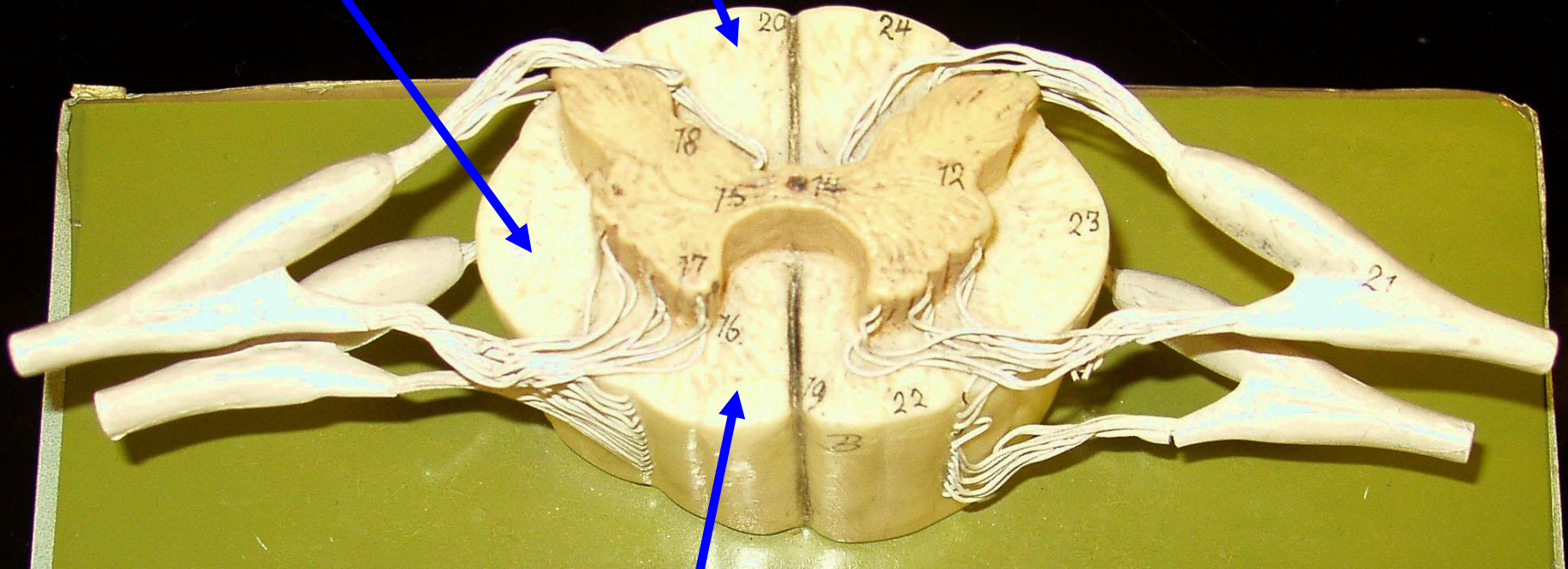

Ventral Funiculus

**Remember: You can use
Ventral or Anterior**



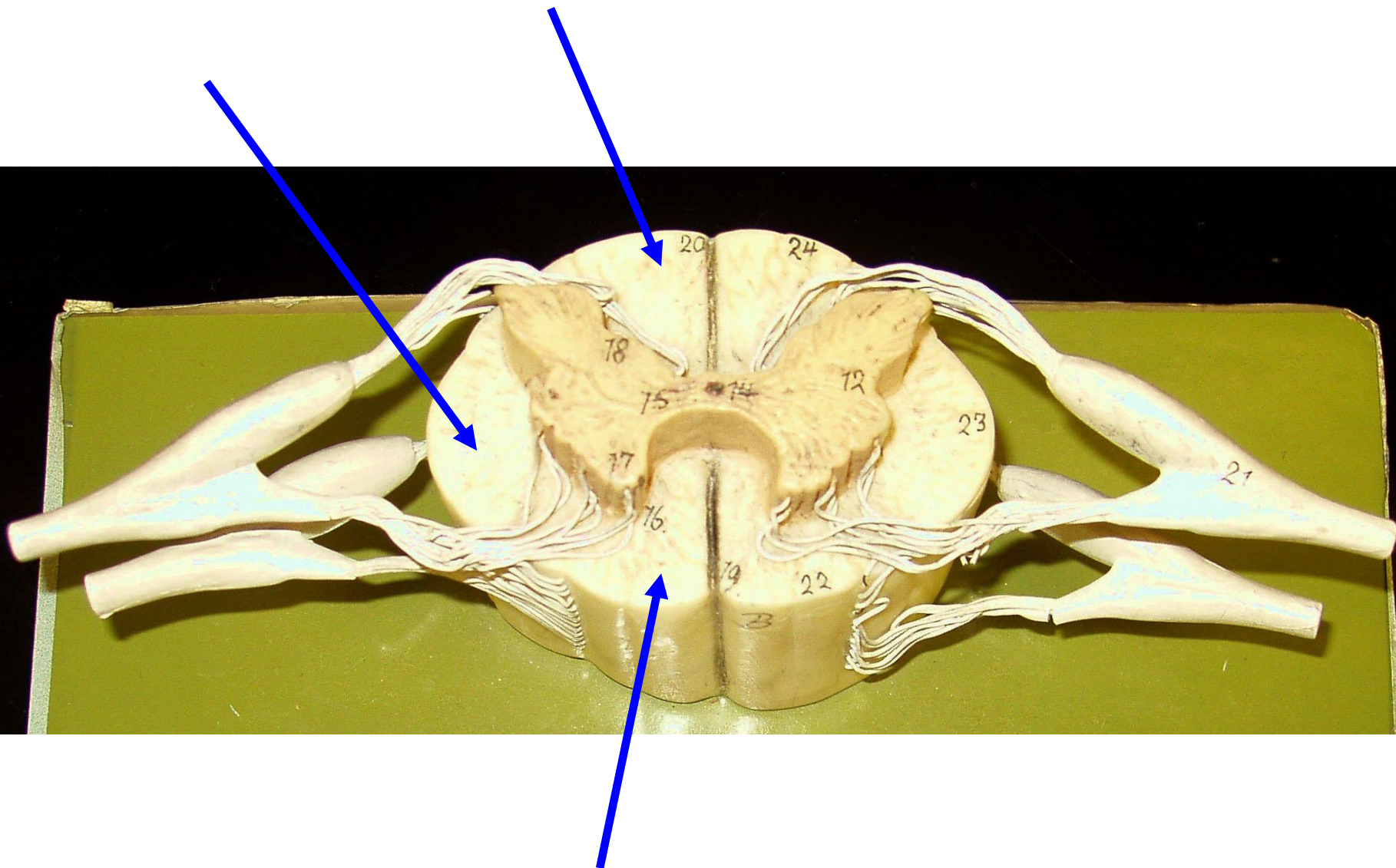

**Remember: You can use
Dorsal or Posterior**

Dorsal Horn

Lateral Horn



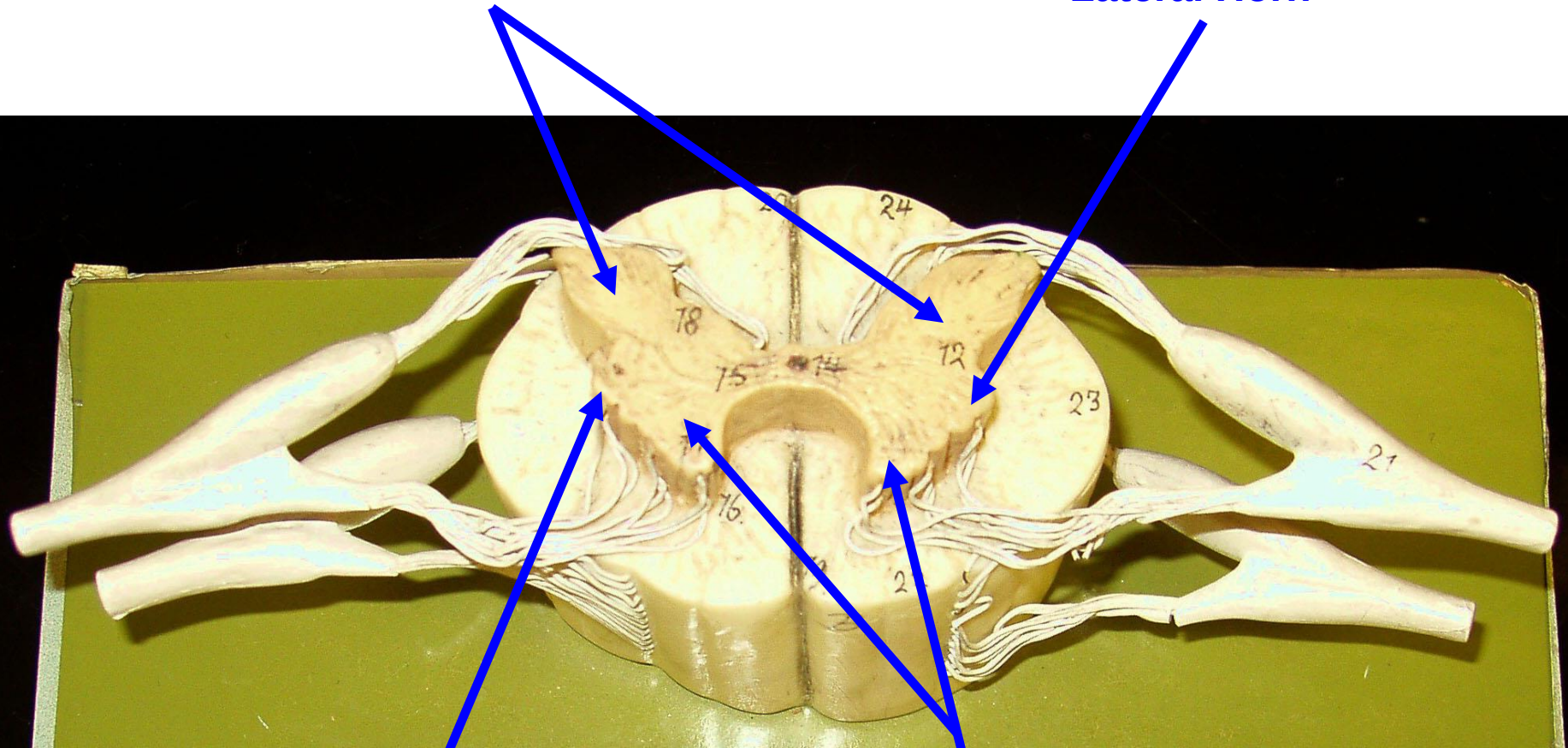

Lateral Horn

Ventral Horn

**Remember: You can use
Ventral or Anterior**



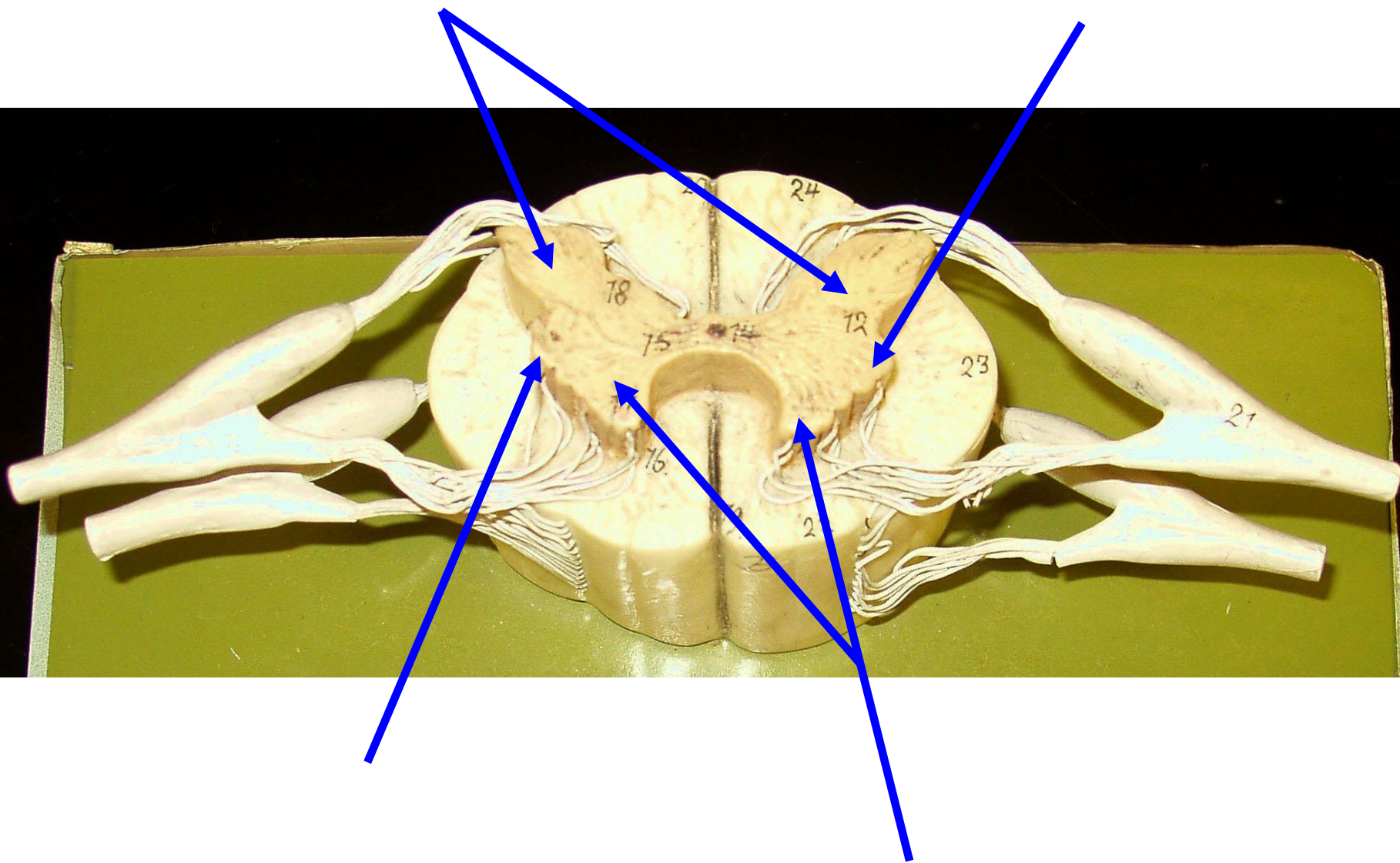

**Remember: You can use
Dorsal or Posterior**



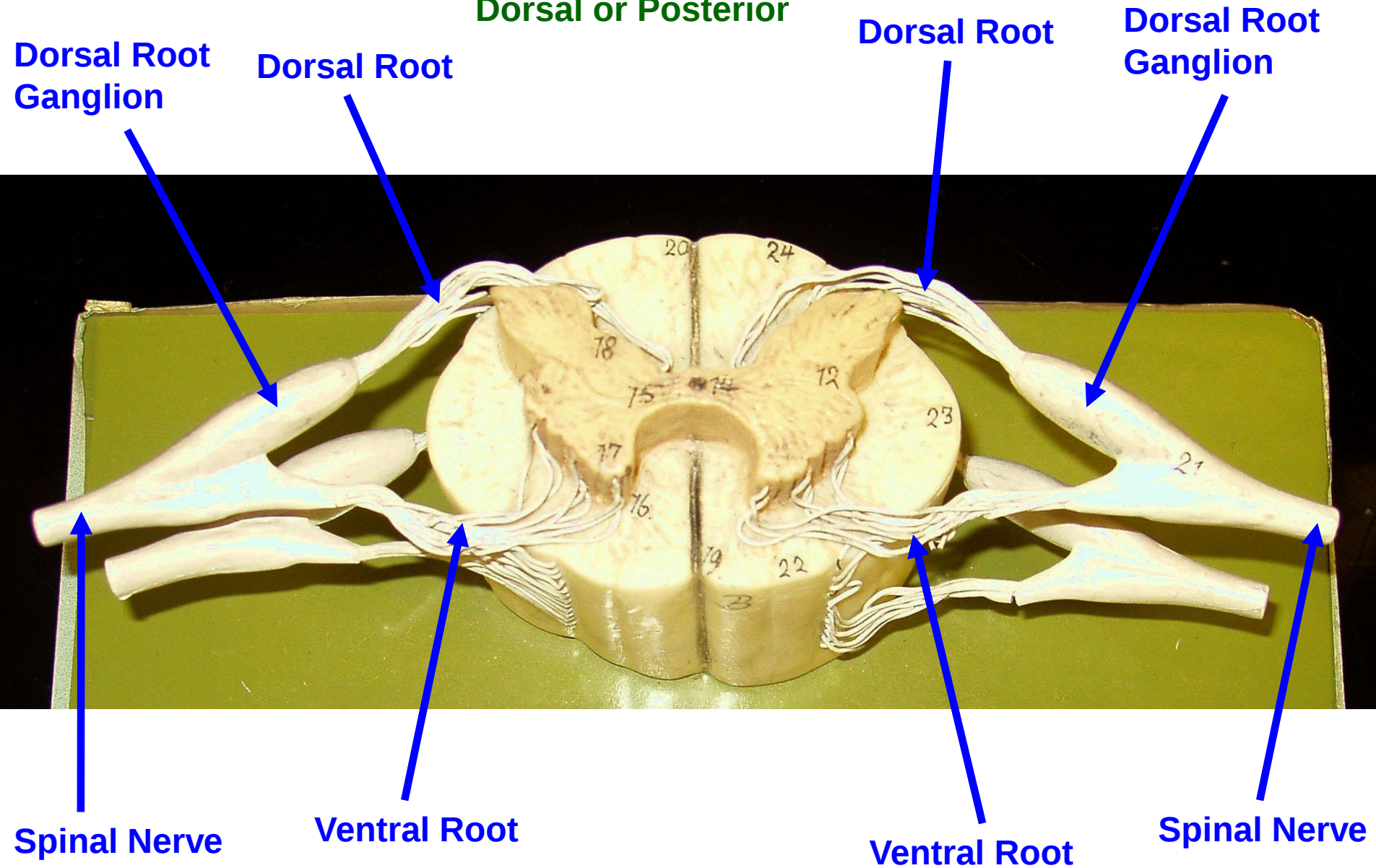

**Remember: You can use
Ventral or Anterior**



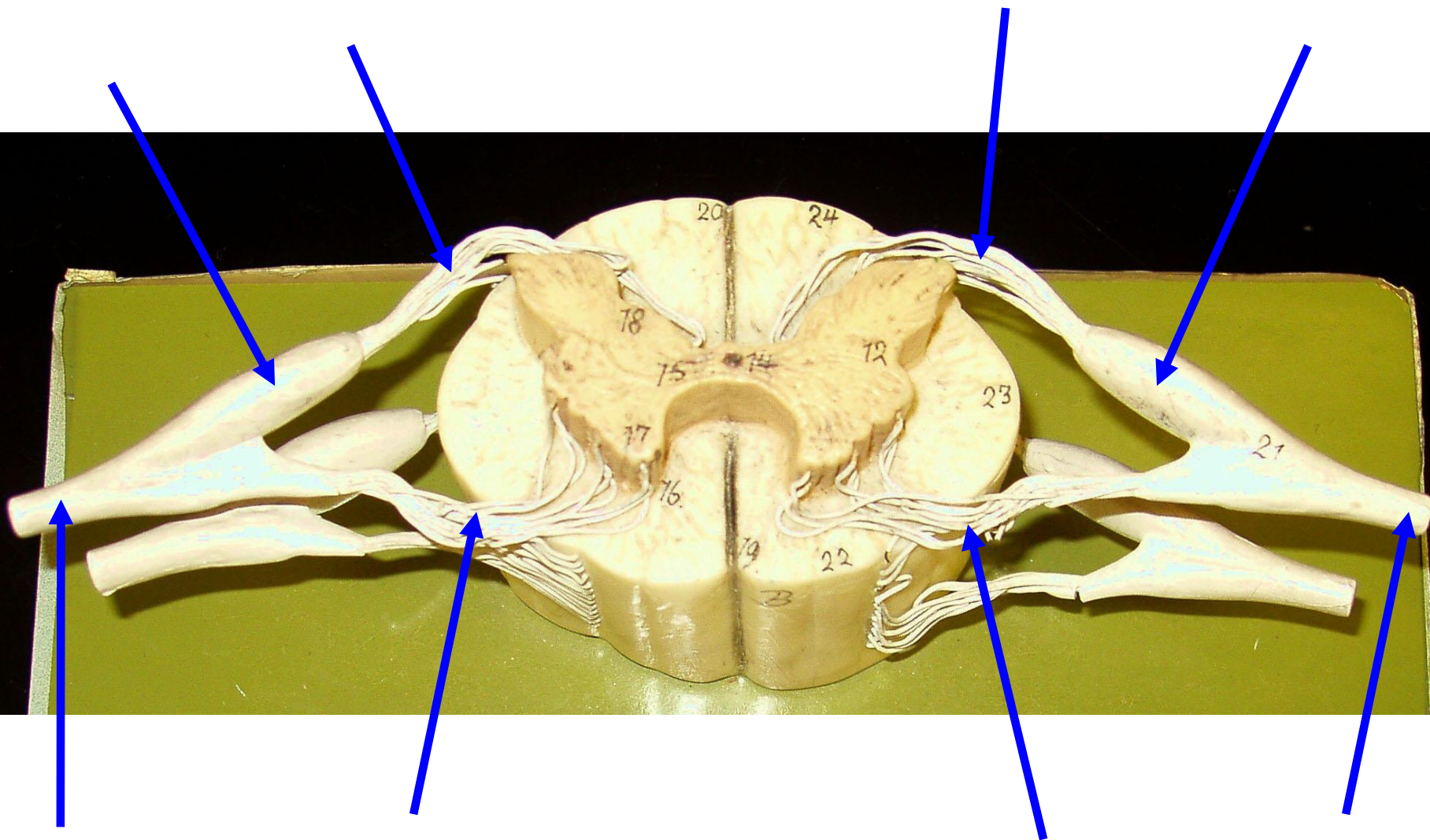

Gray
Commissure

Dorsal Median Sulcus

Remember: You can use
Dorsal or Posterior



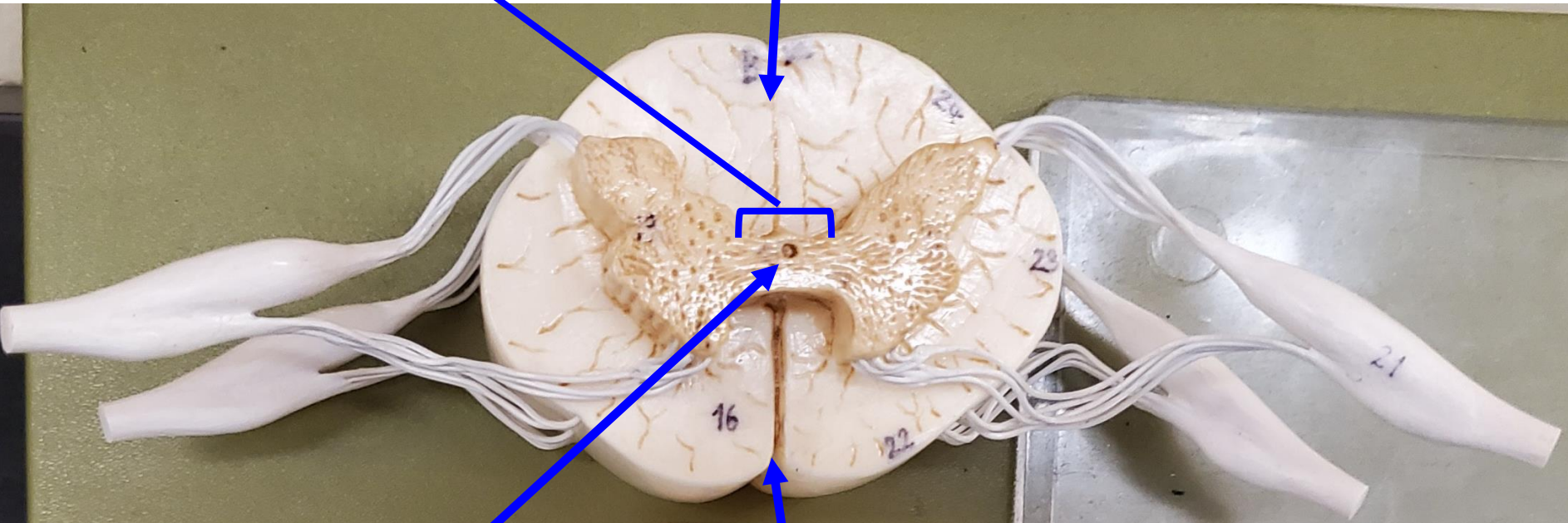

Central Canal

Ventral Median Fissure

Remember: You can use
Ventral or Anterior



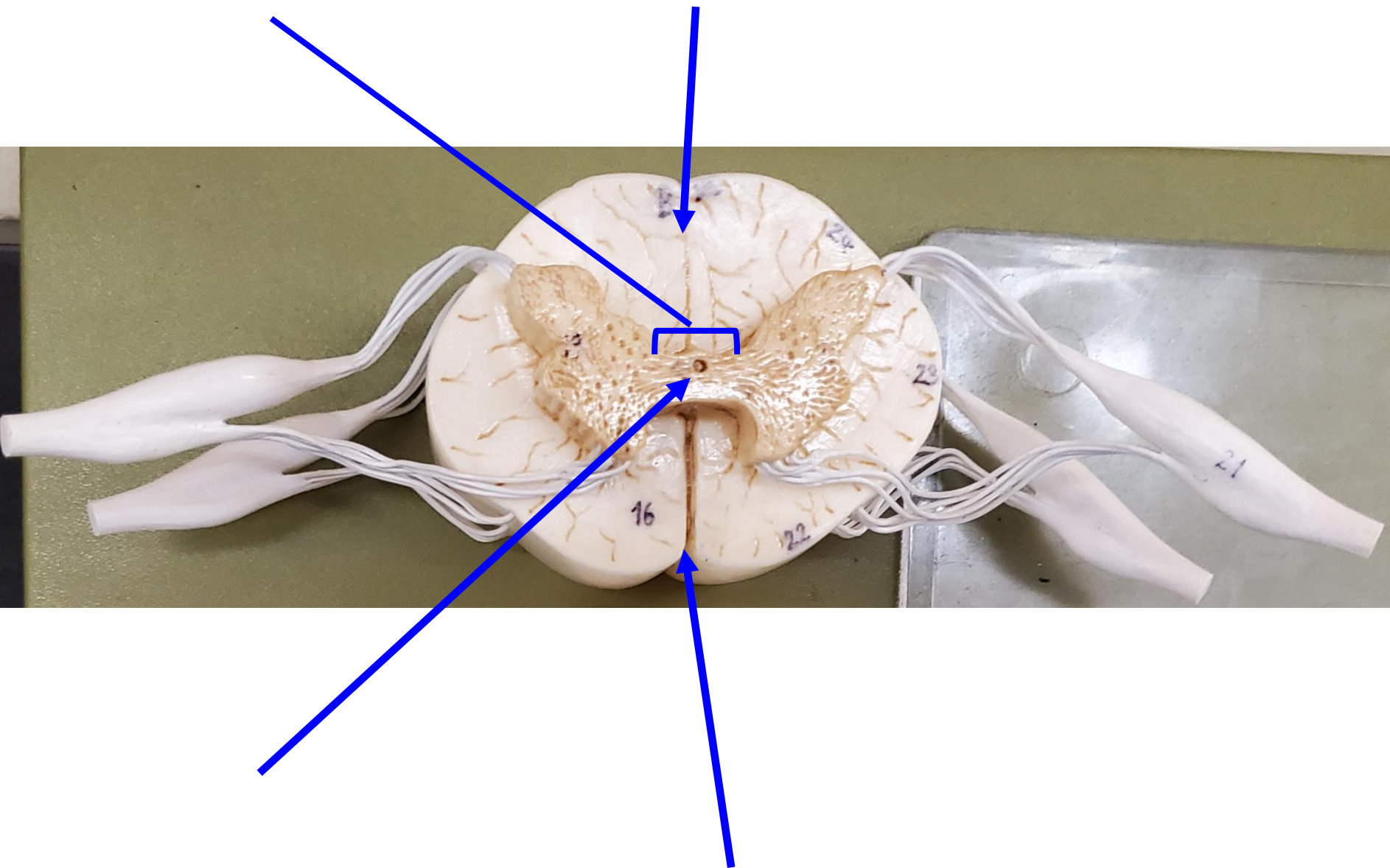

Spinal Cord Histology



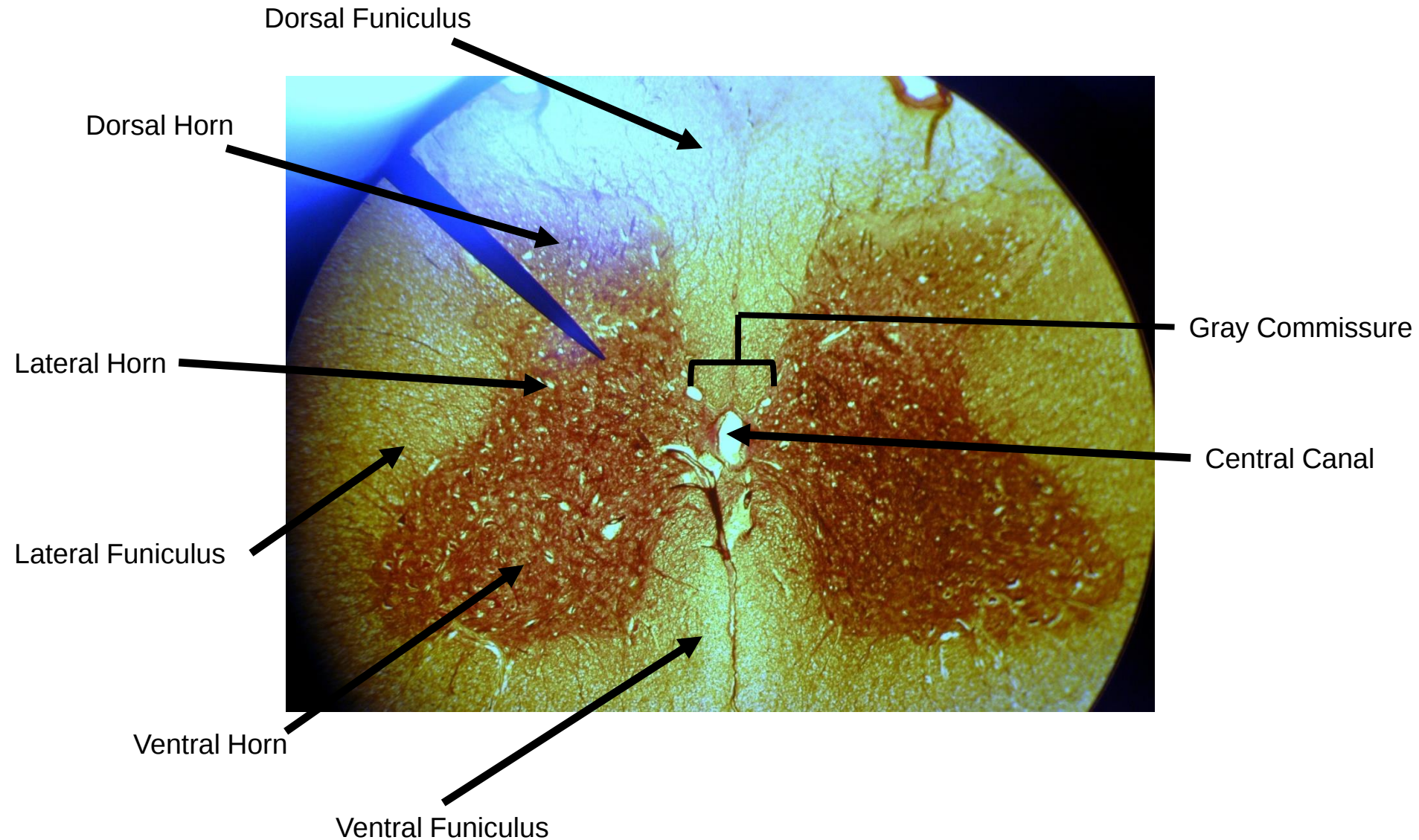

Spinal Cord Histology

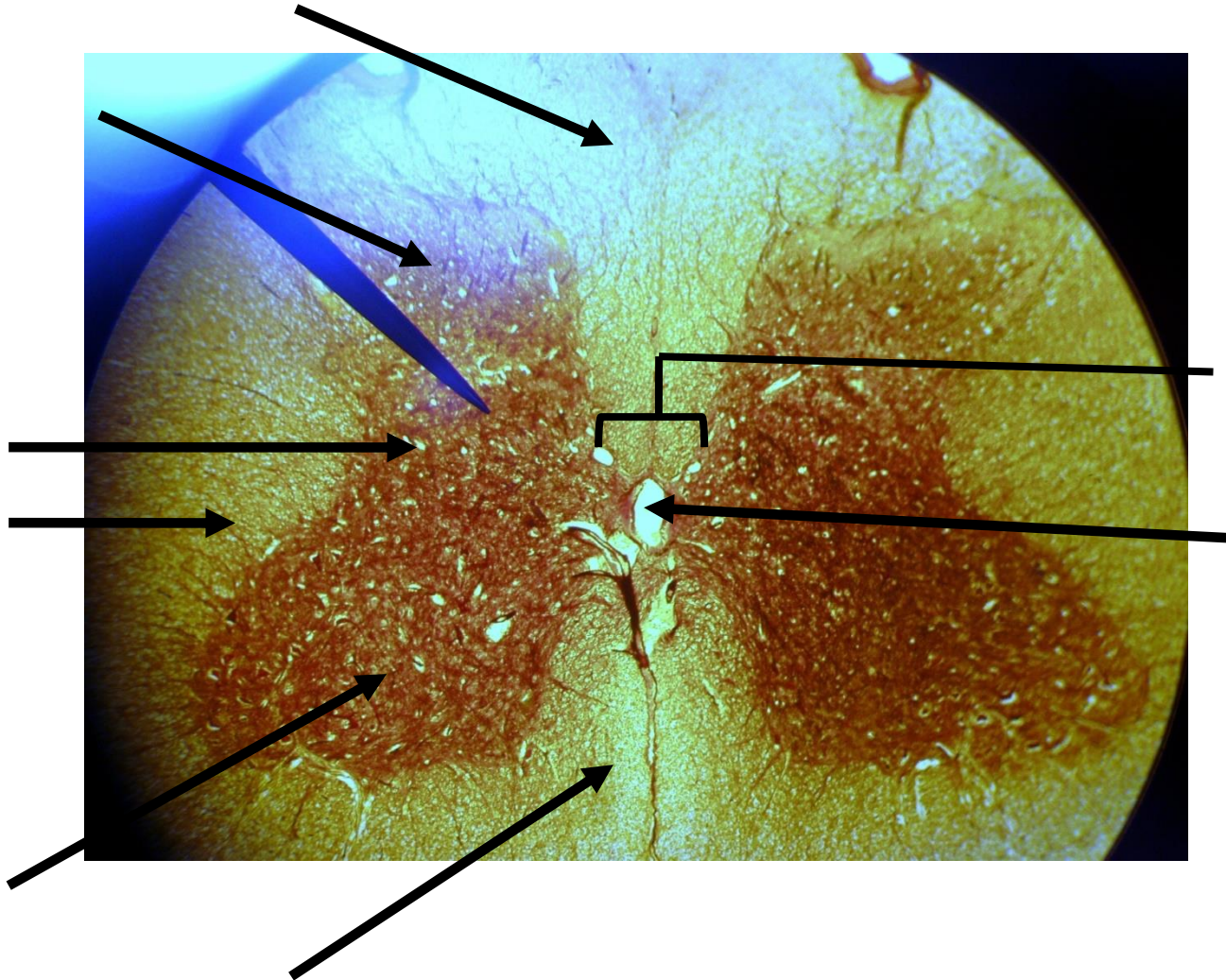

Dorsal Root

Dorsal Root Ganglion

Ventral Root





Spinal Cord Practice

Print out the following slides
and practice labeling them!

